



Reconstruction of a severe mandibular pathological fracture caused by Langerhans cell histiocytosis using a free fibula osteocutaneous flap: a case report

Tamura, Ryosuke

Maeda, Sho

Terashi, Hiroto

(Citation)

Case Reports in Plastic Surgery and Hand Surgery, 5(1):9-13

(Issue Date)

2018-01-10

(Resource Type)

journal article

(Version)

Version of Record

(Rights)

© 2018 The Author(s). Published by Informa UK Limited, trading as Taylor & Francis Group.

This is an Open Access article distributed under the terms of the Creative Commons Attribution-NonCommercial License (<http://creativecommons.org/licenses/by-nc/4.0/>), ...

(URL)

<https://hdl.handle.net/20.500.14094/90005634>



Reconstruction of a severe mandibular pathological fracture caused by Langerhans cell histiocytosis using a free fibula osteocutaneous flap:a case report

Ryosuke Tamura, Sho Maeda & Hiroto Terashi

To cite this article: Ryosuke Tamura, Sho Maeda & Hiroto Terashi (2018) Reconstruction of a severe mandibular pathological fracture caused by Langerhans cell histiocytosis using a free fibula osteocutaneous flap:a case report, Case Reports in Plastic Surgery and Hand Surgery, 5:1, 9-13, DOI: [10.1080/23320885.2017.1421468](https://doi.org/10.1080/23320885.2017.1421468)

To link to this article: <https://doi.org/10.1080/23320885.2017.1421468>



© 2018 The Author(s). Published by Informa UK Limited, trading as Taylor & Francis Group.



Published online: 10 Jan 2018.



Submit your article to this journal [↗](#)



Article views: 396



View Crossmark data [↗](#)

CASE REPORT



Reconstruction of a severe mandibular pathological fracture caused by Langerhans cell histiocytosis using a free fibula osteocutaneous flap: a case report

Ryosuke Tamura^{a,b}, Sho Maeda^a and Hiroto Terashi^b

^aDepartment of Plastic Surgery, Hyogo Prefectural Awaji Medical Center, Sumoto, Hyogo, Japan; ^bDepartment of Plastic Surgery, Kobe University Graduate School of Medicine, Kobe, Hyogo, Japan

ABSTRACT

Langerhans cell histiocytosis (LCH) is a rare disease in which Langerhans cells, which are bone marrow-derived antigen-presenting cells, proliferate in single or multiple organs. We successfully treated a patient with unifocal LCH of the mandible with malocclusion due to a severe pathological fracture, using reconstruction with a vascularised free bone.

ARTICLE HISTORY

Received 22 August 2017
Accepted 20 December 2017

KEYWORDS

Langerhans cell histiocytosis; pathological fracture; vascularised free bone

Introduction

Langerhans cell histiocytosis (LCH) is a rare disease involving the proliferation of Langerhans cells, the antigen-presenting cells derived from the bone marrow in organs, such as the skin, bone, lymph nodes, lung, liver, spleen and the central nervous system [1]. The disease is most likely to occur in the jaw bone in the oral and maxillofacial areas, and the prognosis is relatively good [2]. We report a case of LCH with a severe pathological fracture of mandibular bone that was reconstructed using a free fibula flap.

Patient

A 55-year-old man reported pain in the right lower jaw that had started one year previously. Because the pain increased gradually, he was referred to an oral surgeon. Gross examination revealed perforation of an ulcer in the gum on the bottom right of the jaw (Figure 1). An X-ray showed a bone transmission image in the lower right jaw, floating teeth and a severe pathological fracture of the mandibular body (Figure 2). A computed tomography scan showed a cystic lesion on the same site as the pathological fracture (Figure 2). Because occlusal disharmony due to pathological fracture was observed, an occlusal

correction using rubber traction was performed. A magnetic resonance imaging (MRI) scan showed a low signal on T1-weighted images, and a high signal on T2-weighted images (Figure 3). Haematoxylin–eosin stain of the biopsy showed infiltration of eosinophils, with Langerhans cell-like cells in the periphery. Immunohistochemical staining was S100 protein positive and CD1a positive (Figure 4); therefore, the diagnosis was LCH. There were no abnormal findings in fluorodeoxyglucose-positron emission tomography (FDG-PET) or MRI scans of the head. Therefore, the diagnosis was LCH confined to the mandible, and a mandibular segmental resection and reconstruction using a free fibula flap was performed (Figure 5).

One month after the operation, an intermaxillary fixation was performed to obtain normal occlusion. Normal occlusion was acquired, and no recurrence was observed more than two years after surgery (Figure 6).

Discussion

LCH is a generic term that includes eosinophilic granuloma of the bone, Hand–Schüller–Christian disease, Letterer–Siwe disease, which was previously called Histiocytosis X, pulmonary LCH and Hashimoto–Pritzker disease. Although there are

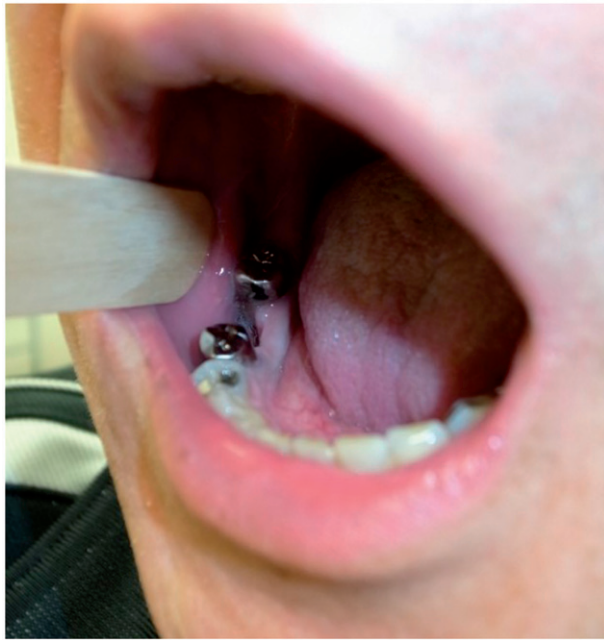

Figure 1. A perforation of the ulcer was observed in the gum on the bottom right jaw.

differences in the peak ages of onset, the locations of the disease and the prognosis, they are all the same disease pathologically [3]. The pathogenesis of this disease is still unknown. The incidence is low and has been reported to be one in 200,000 people [1]. In the Histiocyte Society of the World Health Organisation, LCH is classified into three types: unifocal disease, multifocal single system disease and multifocal multi-system disease [3,4]. The frequency of each is almost the same, ranging from 31% to 36%. Multifocal single system disease and multifocal multisystem disease occur in younger people with increased recurrence rates and mortality [3]. It is reported that approximately 30% of all LCH occurs in the oral and maxillo-facial area, commonly in the jaw bone [5] and more commonly in the mandible than the maxilla [2].

LCH of the jaw bone is frequently present and appears as radiolucent single or multiple lesions. These lesions may cause the teeth to appear as if they are floating in space [6]. In MRI, the lytic lesions seen on radiography and CT are low signal, or isointense to muscle, on T1-weighted images and high signal on T2-weighted images [7]. A technetium 99 m-methylene diphosphonate (Tc-99 m MDP) bone scan shows an abnormal radionuclide concentration in the margins of the lesion. Tc-99 m MDP has been particularly useful for the diagnosis of multiple bone lesions [7]. In recent years, FDG-PET has been reported to be useful for a number of diagnoses [8–10].

For a definitive diagnosis of LCH, the following are required: abundant eosinophilic cytoplasm, a large

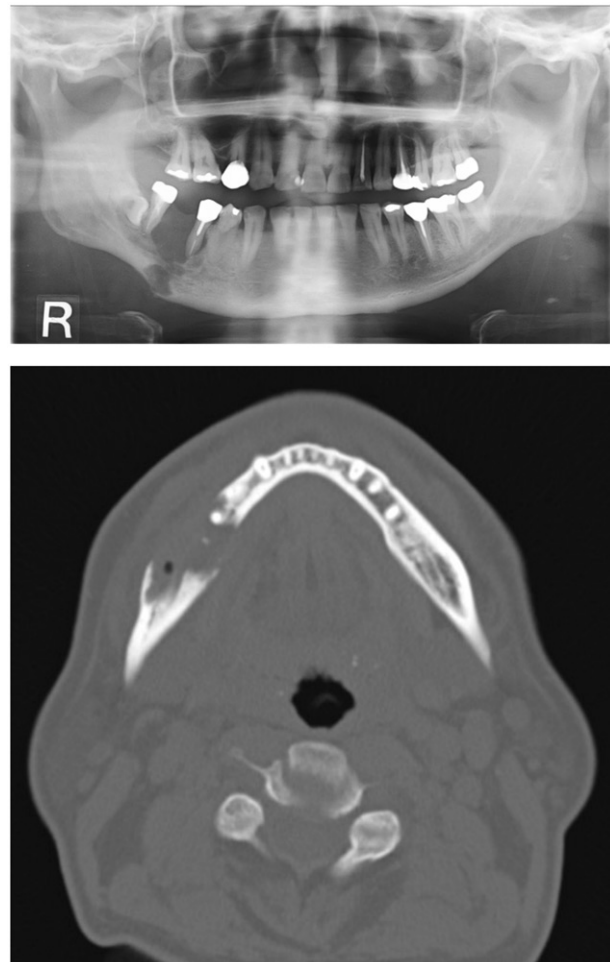

Figure 2. Radiograph showing the bone transmission of the lower right jaw, floating teeth, and a pathological fracture of the mandible body. CT scan shows a cystic lesion on the same site as the pathological fracture.

number of Langerhans cell with a kidney-like or deep groove in the nucleus, an associated infiltration of eosinophils, positive reaction to CD1a or Langerin, and the presence of Birbeck granules (which appear as rod-like or tennis racket-like structures in the Langerhans cells) must be confirmed by electron microscopy.

Treatment has not yet been established, but it differs for the single- and multiple-organ types. For the former, surgical curettage and resection, low-dose radiation therapy, and topical administration of steroids are recommended. In addition, LCH may resolve spontaneously, and many reports have been made that it is good to follow up after a biopsy [7]. For example, a case of LCH in the jaw bone began to shrink at 2 to 3 weeks after biopsy, and there are reports that natural healing has occurred within 2 to 36 months [11,12]. For the latter, chemotherapy with vinblastine, cyclophosphamide, cyclosporine or methotrexate, in combination with systemic or topical administration of

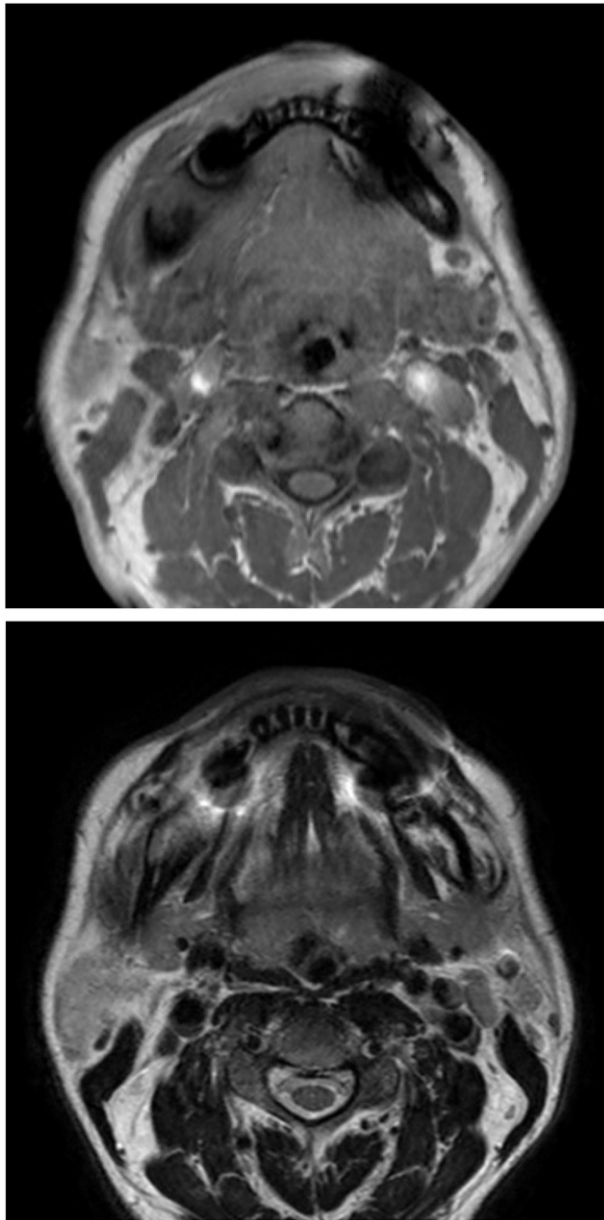

Figure 3. MRI scan shows low signal on T1-weighted images and high signal on T2-weighted images.

steroids, has been reported many times, but there are many options for an effective treatment schedule and the combination of drugs [3,7]. There are reports that bone marrow transplant has been effective in severe cases of refractory LCH [13]. In the case of a single-organ type occurring in a single jaw bone, there have been many cases of good healing achieved by surgical curettage and removal, and there are varying opinions as to whether surgical treatment is most recommended [12]. Similar to this case, there are reports of resected lesions that developed in the jawbone and were reconstructed with a free fibular flap [14,15]. On the other hand, there are reports that surgery should be used only when drug therapy fails, or when

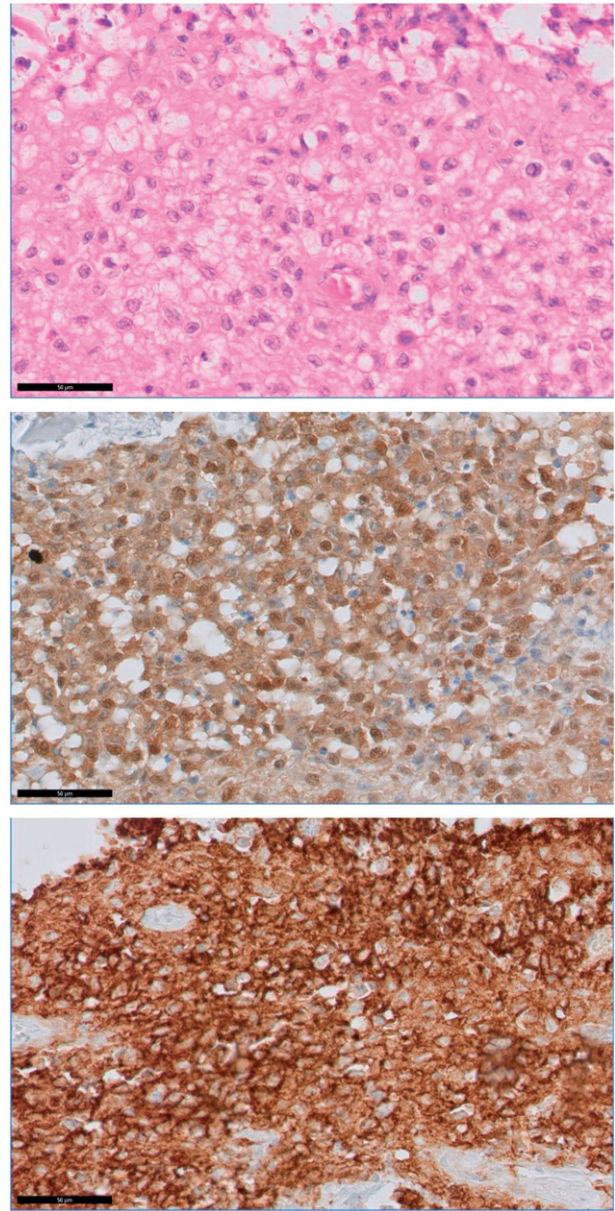

Figure 4. Haematoxylin-eosin staining indicating infiltration of eosinophils. The Langerhans cell-like cells in the periphery were S100 protein positive. The Langerhans cell-like cells in the periphery were CD1a positive.

important tissues such as the optic nerve or spinal cord are affected [16]. There were nine reports of local injections of steroids that were effective [17–23], and the average time to healing was 9.8 months. In this case, based on the fact that it was a single-lesion type, that there was no tendency for shrinkage of the lesion after the biopsy, that the patient was not elderly, that his general condition was good and especially because it was necessary to correct the malocclusion due to a severe pathological fracture as early as possible, segmental resection of the mandible and reconstruction with a free vascularised fibula flap was chosen. As a

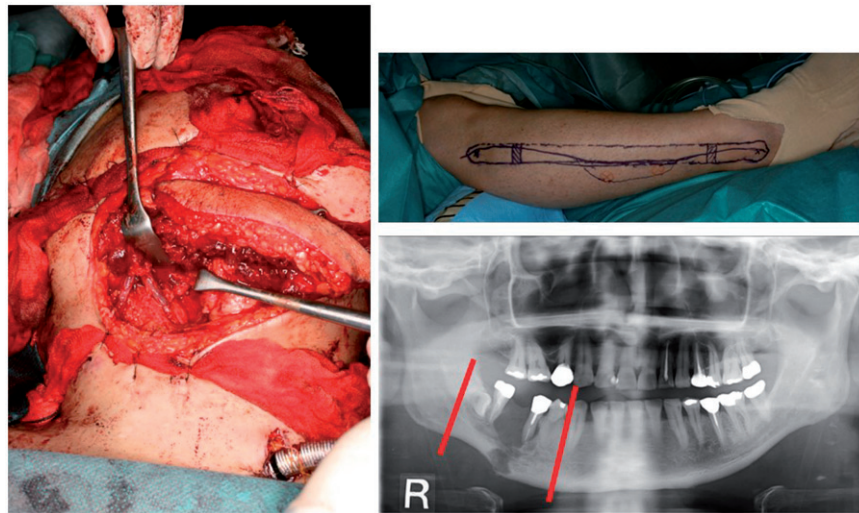

Figure 5. Mandible segmental resection and reconstruction by a free fibula flap were performed.

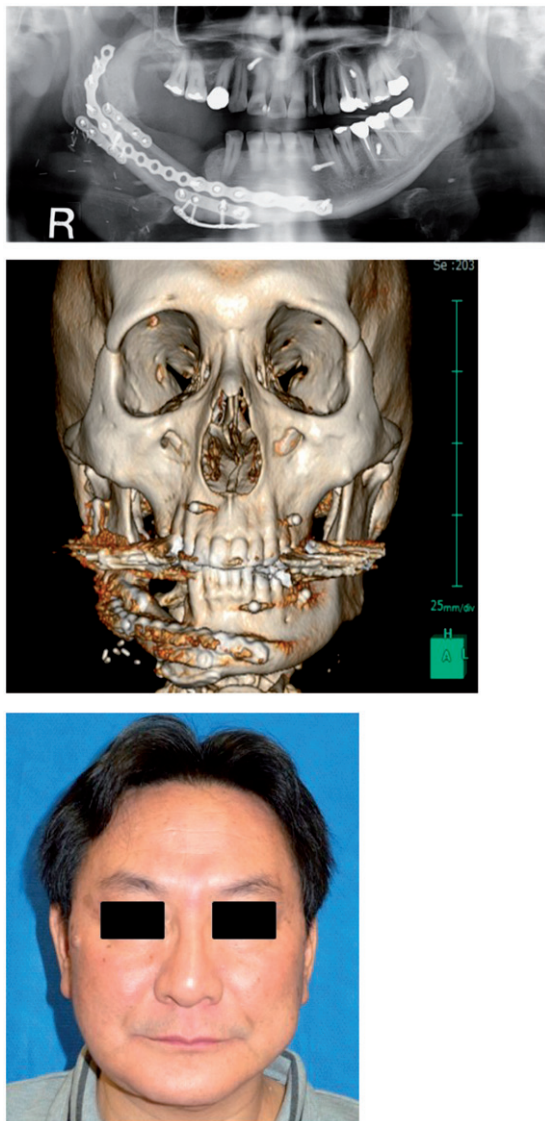

Figure 6. One month after the operation, intermaxillary fixation was performed to obtain a normal occlusion. No recurrence was observed more than two years after surgery.

result, normal occlusion was obtained within a relatively short period of 1 month after surgery.

Conclusions

For unifocal LCH of the mandible bone with malocclusion due to a severe pathological fracture, reconstruction with a vascularised free bone can be a useful option for treatment to obtain normal occlusion as early as possible.

Disclosure statement

No potential conflict of interest was reported by the authors.

References

- [1] Swerdlow SH, Campo E, Harris E. WHO classification of tumours of haematopoietic and lymphoid tissues. Lyon (France): IARC press; 2008; p. 280–282
- [2] Hartman KS. Histiocytosis X: a review of 114 cases with oral involvement. *Oral Surg Oral Med Oral Pathol.* 1980;49:38–54.
- [3] Hicks J, Flaitz CM. Langerhans cell histiocytosis: current insights in a molecular age with emphasis on clinical oral and maxillofacial pathology practice. *Oral Surg Oral Med Oral Pathol Oral Radiol Endod.* 2005;100:S42–S66.
- [4] Favara BE, Feller AC, Pauli M, et al. Contemporary classification of histiocytic disorders. The WHO committee on histiocytic/reticulum cell proliferations. Reclassification Working Group of the Histiocyte Society. *Med Pediatr Oncol.* 1997;29:157–166.
- [5] Rees J, Paterson AW. Langerhans cell histiocytosis in an adult. *Br J Oral Maxillofac Surg.* 2009;47:52–53.
- [6] Nakamura S, Bessho K, Nakao K, et al. Langerhans' cell histiocytosis confined to the jaw. *J Oral Maxillofac Surg.* 2005;63:989–995.

- [7] Hoover KB, Rosenthal DI, Mankin H. Langerhans cell histiocytosis. *Skeletal Radiol.* 2007;36:95–104.
- [8] Kaste SC, Rodriguez-Galindo C, McCarville ME, et al. PET-CT in pediatric Langerhans cell histiocytosis. *Pediatr Radiol.* 2007;37:615–622.
- [9] McCarville MB. New frontiers in pediatric oncologic imaging. *Cancer Imaging.* 2008;8:87–92.
- [10] Phillips M, Allen C, Gerson P, et al. Comparison of FDG-PET scans to conventional radiography and bone scans in management of Langerhans cell histiocytosis. *Pediatr Blood Cancer.* 2009;52:97–101.
- [11] Namai T, Yusa H, Yoshida H. Spontaneous remission of a solitary eosinophilic granuloma of the mandible after biopsy: a case report. *J Oral Maxillofac Surg.* 2001;59:1485–1487.
- [12] Key SJ, O'Brien CJ, Silvester KC, et al. Eosinophilic granuloma: resolution of maxillofacial bony lesions following minimal intervention. Report of three cases and a review of the literature. *J J Craniomaxillofac Surg.* 2004;32:170–175.
- [13] Stoll M, Freund M, Schmid H, et al. Allogeneic bone marrow transplantation for Langerhans' cell histiocytosis. *Cancer.* 1990;66:284–288.
- [14] Aydin MA, Baykul T, Nasir S, et al. Misdiagnosed widespread eosinophilic granuloma of the mandible. *J Craniofac Surg.* 2012;23:e361–e364.
- [15] Kessler P, Wiltfang J, Schultze-Mosgau S, et al. Langerhans cell granulomatosis: a case report of polyostotic manifestation in the jaw. *Int J Oral Maxillofac Surg.* 2001;30:359–361.
- [16] Irving RM, Broadbent V, Jones NS. Langerhans' cell histiocytosis in childhood: management of head and neck manifestations. *Laryngoscope.* 1994;104:64–70.
- [17] Cohen M, Zornoza J, Cangir A, et al. Direct injection of methylprednisolone sodium succinate in the treatment of solitary eosinophilic granuloma of bone: a report of 9 cases. *Radiology.* 1980;136:289–293.
- [18] Jones LR, Toth BB, Cangir A. Treatment for solitary eosinophilic granuloma of the mandible by steroid injection: report of a case. *J Oral Maxillofac Surg.* 1989;47:306–309.
- [19] Watzke IM, Millesi W, Kermer C, et al. Multifocal eosinophilic granuloma of the jaw: long-term follow-up of a novel intraosseous corticoid treatment for recalcitrant lesions. *Oral Surg Oral Med Oral Pathol Oral Radiol Endod.* 2000;90:317–322.
- [20] Putters TF, de Visscher JG, van Veen A, et al. Intralesional infiltration of corticosteroids in the treatment of localized langerhans' cell histiocytosis of the mandible: report of known cases and tree new cases. *Int J Oral Maxillofac Surg.* 2005;34:571–575.
- [21] Nakagawa Y, Idesaki S, Matsumoto K, et al. Treatment for localized Langerhans' cell histiocytosis of the maxilla by corticosteroid injection: a case report. *Int J Oral Sci.* 2007;4:59–62.
- [22] Moralis A, Kunkel M, Kleinsasser N, et al. Intralesional corticosteroid therapy for mandibular langerhans cell histiocytosis preserving the intralesional tooth germ. *Oral Maxillofac Surg.* 2008;12:105–111.
- [23] Esen A, Dolanmaz D, Kalaycı A, et al. Treatment of localized Langerhans' cell histiocytosis of the mandibular with intralesional steroid injection: report of a case. *Oral Surg Oral Med Oral Pathol Oral Radiol Endod.* 2010;109:53–58.