



# Current status and trend of laparoscopic right hemicolectomy for colon cancer

Matsuda, Takeru  
Yamashita, Kimihiro  
Hasegawa, Hiroshi  
Utsumi, Masako  
Kakeji, Yoshihiro

---

## (Citation)

Annals of Gastroenterological Surgery, 4(5):521-527

## (Issue Date)

2020-09

## (Resource Type)

journal article

## (Version)

Version of Record

## (Rights)

© 2020 The Authors. Annals of Gastroenterological Surgery published by John Wiley & Sons Australia, Ltd on behalf of The Japanese Society of Gastroenterology.  
This is an open access article under the terms of the Creative Commons Attribution License, which permits use, distribution and reproduction in any medium, provided th...

## (URL)

<https://hdl.handle.net/20.500.14094/90007519>



# Current status and trend of laparoscopic right hemicolectomy for colon cancer

Takeru Matsuda<sup>1,2</sup>  | Kimihiro Yamashita<sup>1</sup> | Hiroshi Hasegawa<sup>1</sup>  | Masako Utsumi<sup>1</sup> | Yoshihiro Kakeji<sup>1</sup> 

<sup>1</sup>Division of Gastrointestinal Surgery, Department of Surgery, Kobe University Graduate School of Medicine, Kobe, Japan

<sup>2</sup>Division of Minimally Invasive Surgery, Department of Surgery, Kobe University Graduate School of Medicine, Kobe, Japan

## Correspondence

Takeru Matsuda, Division of Minimally Invasive Surgery, Department of Surgery, Kobe University Graduate School of Medicine, 7-5-2 Kusunoki-chuo, Chuo-ku, Kobe 650-0017, Japan.  
Email: takerumatsuda@nifty.com

## Abstract

Laparoscopic right hemicolectomy (LRH) is utilized worldwide as one of the standard surgical treatments for right-sided colon cancer. However, there have been issues concerning its applicability, techniques, and trend. The present study aimed to elucidate the current status and trend of LRH by reviewing literature focusing on important issues associated with this surgery. Based on previous studies, LRH most likely provides better short-term outcomes and similar oncological outcomes compared to open surgery. Despite the increasing use of robotic approach in this surgery, it seems to have always been associated with longer operative times and greater hospital cost with limited advantage. Intracorporeal anastomosis seems to improve short-term outcomes, such as quicker recovery of bowel function, compared to extracorporeal anastomosis. However, it does not contribute to shorter hospital stay. With regard to dissection technique, various approaches, and landmarks have been advocated to overcome the technical difficulty in LRH. This difficulty is likely to be caused by anatomical variation, especially in venous structures. The superiority of one approach or landmark over another is still argued about due to the lack of large-scale prospective studies. However, deep understanding both of anatomical variation and characteristics of each approach would be of extreme importance to minimize adverse effects and maximize patient benefit after LRH.

## KEYWORDS

colon cancer, laparoscopic right hemicolectomy, open surgery, robotic surgery

## 1 | INTRODUCTION

Since the first report of laparoscopic surgery for colorectal cancer in 1991,<sup>1</sup> its popularity has been increasing worldwide based on evidence that laparoscopic surgery provides better short-term outcomes and similar oncological outcomes compared with open surgery, supported by previous large randomized clinical trials (RCTs).<sup>2-5</sup> Laparoscopic right hemicolectomy (LRH) is one of the

most common procedures in colorectal cancer surgery, which is employed for right-sided colon cancer. However, it has several unique issues unlike other colorectal cancer surgeries. There were several different approaches for lymph node dissection (i.e. medial-to-lateral, lateral-to-medial, and cranial-to-caudal) and reconstruction (i.e. intracorporeal and extracorporeal). Furthermore, there are anatomical variations in vascular structures encountered during LRH, and various landmarks have been proposed for a successful surgery.

This is an open access article under the terms of the Creative Commons Attribution License, which permits use, distribution and reproduction in any medium, provided the original work is properly cited.

© 2020 The Authors. *Annals of Gastroenterological Surgery* published by John Wiley & Sons Australia, Ltd on behalf of The Japanese Society of Gastroenterology

The optimal extent of lymphadenectomy is also being discussed. In fact, open surgery is still preferred and performed in a considerable number of cases despite the strong evidence demonstrating the superiority of laparoscopic surgery in terms of short-term outcomes.<sup>6</sup> In recent years, utilization of robotic approach has been reported as an alternative to LRH.

Based on the annual report of the Japanese National Clinical Database (NCD), right hemicolectomy has been more widely and frequently performed by non-board-certified surgeons in gastroenterology compared with low anterior resection.<sup>7</sup> However, the 30-day mortality rate is consistently higher in right hemicolectomy than low anterior resection. The rate of laparoscopic surgery in right hemicolectomy is also markedly lower than that in low anterior resection according to the Japanese NCD.<sup>8</sup> These findings might reveal some clinical problems to be analyzed or discussed on LRH.

Thus, its applicability, techniques, and trend are chaotic, although LRH is popular and widespread as one of the standard surgical treatments for right-sided colon cancer. The present article aimed to elucidate the current status and trend of LRH by reviewing literature focusing on important issues associated with this surgery.

## 2 | LAPAROSCOPIC VS OPEN APPROACH

Previous major randomized trials have already reported the superiority of short-term outcomes and non-inferiority of oncological outcomes of laparoscopic surgery for colon cancer compared with open surgery.<sup>2-5</sup> Even for advanced colon cancer with clinical stage II/III, better short-term outcomes and similar overall survival in laparoscopic surgery compared with open surgery with a low conversion rate of 5.4% were demonstrated by the Japan Clinical Oncology Group (JCOG) 0404 trial.<sup>9,10</sup> When focusing on LRH, similar outcomes in favor of laparoscopic surgery were demonstrated by recent studies.<sup>11-16</sup> In 2015, Arezzo et al reported that the mortality and morbidity rate was lower in the laparoscopic group than the open group (1.2% vs 3.4%;  $P = .031$ ; and 16.8% vs 24.2%;  $P = .007$ , respectively) based on their systematic review on 3049 patients.<sup>11</sup> Moreover, Rausa et al reported in their meta-analysis a significantly higher risk of overall complication and reoperation in the open surgery group compared to the total laparoscopic surgery group.<sup>14</sup> Hospital stay was also markedly longer in the open group than in the total laparoscopic group. On the other hand, the contrasting results were demonstrated by Jurowich et al using a propensity score analysis of patient data in the DGAV StuDoQ|ColonCancer registry in Germany.<sup>6</sup> In their study, the laparoscopic surgery resulted in significantly shorter hospital stay (odds ratio [OR], 0.55; 95% Confidence Interval [CI], 0.47-0.64) and significantly longer operative time (OR, 2.32; CI, 1.98-2.71) than the open group. There was no significant difference with regard to the rate of postoperative complications, such as anastomotic insufficiency, ileus, and reoperation, between the groups. However, in the original database prior to propensity score matching, only 18.7% of patients (935 of 4062 patients) received laparoscopic surgery, and the conversion rate to open surgery

was 16.5%, which was considerably high. Therefore, LRH offers better short-term outcomes and comparable oncological outcomes compared to open surgery, as long as its surgical quality is assured.

## 3 | LAPAROSCOPIC VS ROBOTIC APPROACH

In contrast, the usefulness of laparoscopic vs robotic right hemicolectomy is still uncertain, although a growing number of comparative studies on that topic have been published in recent years.<sup>17-23</sup> The first comparative study of the outcome of laparoscopic vs robotic right hemicolectomy was reported by Rawlings et al in 2007.<sup>24</sup> In their retrospective study, the total operative time was significantly longer in the robotic surgery group ( $n = 17$ ) than the laparoscopic surgery group ( $n = 15$ ) (218.9 min vs 169.2 min;  $P = .002$ ). The robotic surgery group demonstrated a significant increase in total operating room (OR) cost, OR personnel cost, OR supply cost, and OR time cost. The first RCT of robotic vs laparoscopic right colectomy was reported by Park et al in 2012.<sup>25</sup> In their study, hospital stay, operative complications, postoperative pain score, resection margin clearance, and number of harvested lymph nodes were similar in both groups. The operative time was longer, and the overall hospital cost was higher in the robotic group (195 min vs 130 min;  $P < .001$ ; and USD, \$12,235 vs \$10,320;  $P = .013$ , respectively). They concluded that robotic right colectomy provided no benefit to justify greater cost. Recent review by Solaini et al demonstrated similar outcomes, such as longer operative time and higher hospital cost in the robotic surgery.<sup>21</sup> The most recent meta-analysis compared open surgery, laparoscopic-assisted surgery, total laparoscopic surgery (with intracorporeal anastomosis), and robotic right hemicolectomy to assess the short-term outcomes.<sup>14</sup> Based on their analysis, the overall complication rate was similar between robotic and total laparoscopic surgery but higher in open and laparoscopic-assisted surgery than robotic surgery. The operative time was similar between robotic and total laparoscopic surgery, and hospital stay was significantly longer in laparoscopic-assisted surgery than robotic surgery. Their meta-analysis revealed that the short-term outcomes following robotic and total LRH were superior to standard laparoscopic and open surgeries. Nevertheless, the use of robotic approach for right hemicolectomy is still argued about due to its association with longer operative times and greater hospital cost with limited advantage of its use. Therefore, laparoscopy is currently the most commonly utilized approach in right hemicolectomy.

## 4 | DISSECTION APPROACH

Laparoscopic dissection in right hemicolectomy was originally initiated by using a lateral-to-medial approach to reproduce the same steps usually performed in conventional open surgery, where the white line of Toldt's fascia is incised first and the vascular pedicles divided last (Figure 1A).<sup>26</sup> Thereafter, some experts in laparoscopic colorectal surgery introduced a medial-to-lateral approach, which

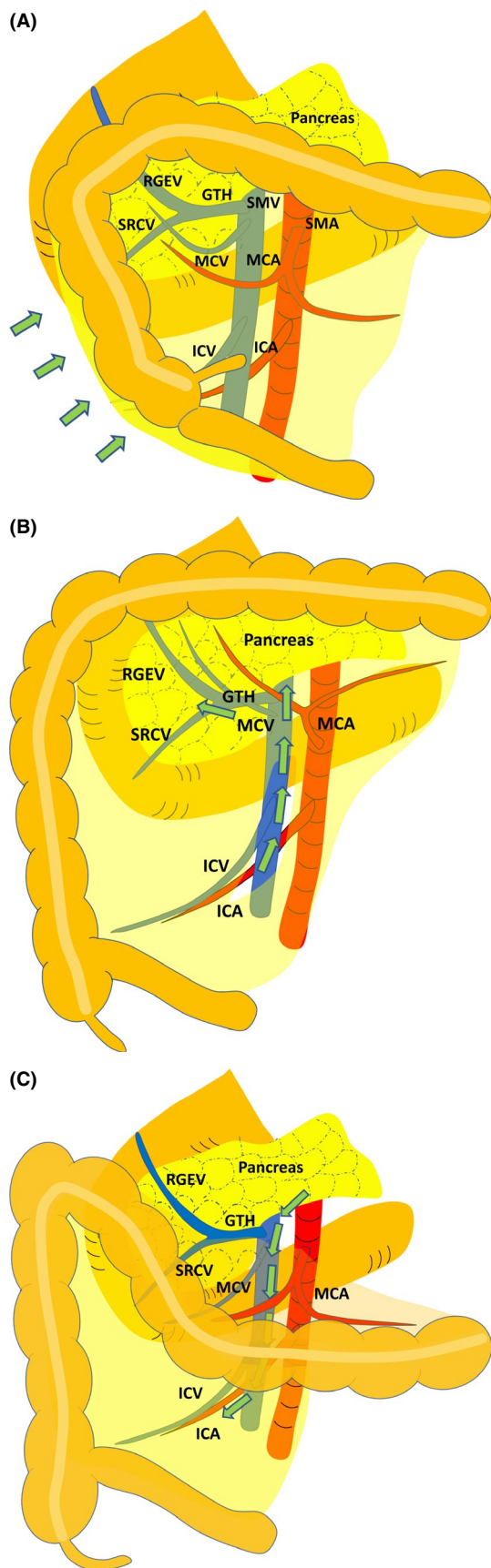

**FIGURE 1** Approaches in laparoscopic right hemicolectomy. A, A lateral-to-medial approach. B, A medial-to-lateral approach. C, A cranial-to-caudal approach. GTH, gastroduodenal trunk of Henle; ICA, ileocolic artery; ICV, ileocolic vein; MCA, middle colic artery; MCV, middle colic vein; RGEV, right gastroepiploic vein; SMA, superior mesenteric artery; SMV, superior mesenteric vein; SRCV, superior right colic vein

of the European Association for Endoscopic Surgery stated that medial-to-lateral approach was recommended as the preferred approach for laparoscopic colectomy.<sup>31</sup> According to the retrospective comparative study by Rotholtz et al in 2009, the operative time for LRH was significantly shorter in the medial-to-lateral approach than in the lateral-to-medial approach (148.6 min vs 185.6 min;  $P = .009$ ); however, the morbidity and mortality did not differ between the groups.<sup>30</sup> A meta-analysis comparing these two approaches in laparoscopic colorectal surgery demonstrated similar results, including the advantages of shorter operative time and possibly lower conversion rate in the medial approach.<sup>32,33</sup> However, in LRH, a cranial-to-caudal approach, another representative approach, has been recently developed and utilized, which first involves opening of the omental bursa, early exposure and dissection of medial colic vessels, and subsequent lymph node dissection along the surgical trunk in either top-to-bottom or bottom-to-top manner (Figure 1C).<sup>34,35</sup> Although the comparative study on the medial, lateral, and cranial approaches is very limited, Li et al performed a network meta-analysis comparing these three different approaches in LRH in 2017.<sup>36</sup> According to their data, the lateral approach needed shorter postoperative flatus recovery time than both medial and cranial approaches. The length of hospital stay was also shorter in the lateral approach compared with the medial approach. The cranial approach achieved less postoperative complications, including anastomotic leak, ileus, wound infection, pneumonia, acute urinary retention, wound hernia, and postoperative hemorrhage than the medial approach. Interestingly, the operative time did not differ between the groups. Generally, the lateral-to-medial dissection in laparoscopic colectomy is technically demanding due to limited operative space and insufficient maneuverability of the straight laparoscopic forceps. To overcome these difficulties in LRH, new laparoscopic approaches, such as pincer approach, artery-first approach, and uncinate process first approach are emerging.<sup>37–40</sup> Suprapubic bottom-to-up approach has also been developed for robotic right hemicolectomy.<sup>41</sup> Taken together, the superiority of one approach over another is still debated, and prospective studies on a large scale would be needed for further evaluation.

## 5 | ANASTOMOTIC TECHNIQUE

It is also important to ascertain whether anastomotic technique after LRH, intracorporeal anastomosis (IA), or extracorporeal anastomosis (EA) is superior. Previous retrospective studies reported controversial results. Some investigators have demonstrated earlier recovery of bowel function, lower morbidity, and shorter hospital

involves the division of the vascular pedicle first, followed by mobilization of the mesentery, and finally division of the colon from the white line of Toldt's fascia (Figure 1B).<sup>27–30</sup> In 2004, a consensus

stay in patients with IA compared to those with EA,<sup>42-44</sup> while other investigators did not illustrate any significant advantages in IA.<sup>45-47</sup> Recently, two important RCTs comparing these two techniques after LRH were conducted.<sup>48,49</sup> One double-blinded RCT in Italy by Allix et al demonstrated a quicker recovery of bowel function after IA than EA (gas, 2 days; interquartile range [IQR], 2-3 vs 3 days; IQR, 2-3,  $P = .003$ ; stool, 4 days; IQR, 3-5 vs 4.5 days; IQR, 3-5,  $P = .032$ ).<sup>48</sup> However, the median length of hospital stay was similar between the groups (6 days; IQR, 5-7 vs 6 days; IQR, 5-8;  $P = .839$ ). The median operative time was also comparable between the groups. No significant differences were observed in the length of skin incision, morbidity, reoperation rate, and readmission rate between the two groups. Another RCT from Spain reported the superiority of IA to EA in various short-term outcomes.<sup>49</sup> Although surgery with IA had a longer operative time, it resulted in shorter wound length (6.7 cm vs 8.7 cm;  $P < .001$ ), quicker recovery of digestive function (2.3 days vs 3.3 days;  $P = .003$ ), lower incidence of paralytic ileus (13% vs 30%;  $P = .022$ ), less postoperative analgesia, less gastrointestinal bleeding (3% vs 14%;  $P = .031$ ), and less grade I and II complications according to Clavien-Dindo classification. There was no difference in terms of the duration of hospital stay between the groups (5.7 days for IA vs 6.6 days for EA;  $P = .194$ ). Just recently, Widmar et al reported that the 1-year estimated incisional hernia rate was 12% for extracorporeal and 2% for intracorporeal anastomoses ( $P = .007$ ) after robotic right colectomy.<sup>50</sup> As a result, IA seems to improve short-term outcomes, such as earlier recovery of bowel function, although it does not contribute to shorter hospital stay.

## 6 | D3 OR CME/CVL?

Since complete mesocolic excision with central vascular ligation (CME/CVL) was proposed for colon cancer surgery, CME/CVL has been regarded as the principal procedure for laparoscopic colon cancer surgery.<sup>51-54</sup> In this method, the tumor is resected using the embryologic tissue planes along with the entire regional mesocolon in an intact peritoneal and fascial lined package.<sup>53</sup> In LRH, using this method, lymph nodes along the ileocolic, middle colic, and superior mesenteric vessels and peripancreatic and gastropiploic lymph nodes should be dissected.<sup>53,54</sup> Previous studies have demonstrated the improved oncological or pathological results after this surgery compared to conventional surgery.<sup>54-56</sup> A population-based cohort study employing 1069 patients with right-sided colon cancer in Denmark reported that the 5.2-year cumulative incidence of recurrence was 9.7% in the CME group compared with 17.9% in the control group, and that the absolute risk reduction of CME after 5.2 years was 8.2% (95% CI, 4.0-12.4;  $P = .00015$ ).<sup>56</sup> On the other hand, in Japan, D3 dissection is recommended for advanced colon cancer with cT3/4 or cN + according to the Japanese Society for Cancer of the Colon and Rectum (JSCCR) guidelines.<sup>57</sup> The JSCCR defines lymph node classification as follow: pericolic lymph nodes—lymph nodes along the marginal arteries and near the bowel wall; intermediate lymph nodes—lymph nodes along the ileocolic, right

colic, and middle colic arteries; and main lymph nodes—lymph nodes at the origin of the ileocolic, right colic, and middle colic arteries.<sup>58</sup> In Japanese D3 dissection, pericolic, intermediate, and main lymph nodes are removed along with CME. Kanemitsu et al demonstrated the optimal Japanese D3 dissection in right hemicolectomy and reported that 5-year disease-specific survival of patients with stages I, II, and III cancer were 100.0%, 94.5%, and 85.0%, respectively.<sup>59</sup> In their study, the 5-year overall survival (OS) and disease-specific survival (DSS) of patients with metastases to N3 nodes were 36.4% for both, and 5-year OS and DSS of patients with metastases to N2 nodes were 77.6% and 83.5%, respectively. The oncological validity of Japanese D3 for colon cancer has also been demonstrated by several studies in the past, similar to CME/CVL.<sup>9,60-62</sup> According to the interesting study employing 4034 patients with stage III colon cancer (right = 1618, left = 2416) by Kataoka et al, the right-sided cancers more frequently invaded main lymph nodes than left-sided lesions (8.5% vs 3.7%;  $P < .001$ ) and the proportion of patients with a skipped pattern of lymphatic spread was higher in right than in left colon cancer (13.7% vs 9.0%;  $P < .001$ ).<sup>63</sup> These results suggest D3 would be required for clinical stage II/III right-sided colon cancer.

An excellent comparative study of Japanese D3 and CME/CVL was conducted by West et al,<sup>64</sup> concluding that Japanese D3 specimens were significantly shorter (162 mm vs 324 mm;  $P < .001$ ), resulting in a smaller amount of mesentery (8,309 mm<sup>2</sup> vs 17,957 mm<sup>2</sup>;  $P < .001$ ), compared with the European CME/CVL. The distance from the high vascular tie to the bowel wall was comparable. Although the number of dissected lymph nodes for right-sided tumor was smaller in Japanese D3 than European CME/CVL (median, 24 vs 32;  $P = .004$ ), the number of positive nodes did not differ significantly (median, 0 vs 1;  $P = .410$ ). Kobayashi et al focused on the comparison of surgical specimen for stage III colon cancer between Japanese D3 and European CME/CVL and reported similar results.<sup>65</sup> Although the rigid distinction of these two concepts seems difficult, both are based on the same oncological principles.

Besides the oncological aspects, feasibility and safety are also important issues. CME/CVL or D3 is considered technically more difficult than non-CME/CVL or D2. According to the Copenhagen Complete Mesocolic Excision Study (COMES) by Danish Colorectal Cancer Group, intraoperative injury to other organs was more common in CME operations (9.1% vs 3.6% for non-CME resection;  $P < .001$ ), including more superior mesenteric vein injuries (1.7% vs 0.2%;  $P < .001$ ).<sup>66</sup> On the other hand, the multicenter RCT in Russia revealed that the 30-day postoperative morbidity rate was 47% in the D2 group and 48% in the D3 group, with a risk ratio of 1.04 (95% CI, 0.68 to 1.58,  $P = .867$ ).<sup>67</sup> Postoperative recovery, complication and readmission rates did not differ between the groups. Thus, the feasibility and safety of CME/CVL or D3 is still controversial.

As proposed by Sammour et al, optimal D2 lymphadenectomy (removal of pericolic and intermediate nodes to the right side of the SMV) with standard high ligation as a minimum standard and selective CVL (D3 lymphadenectomy) in selected patients, such as cN + disease, would be an ideal stance for colon cancer at the moment.<sup>68</sup>



## 7 | LANDMARK

One of the main reasons for technical difficulties of LRH is anatomical complexity, including the wide variation in vascular anatomy and embryological adhesion of the transverse mesocolon to the adjacent organs. It also contributes to immature standardization of LRH procedure. To overcome these issues, numerous studies on reliable landmarks for successful LRH have been published.

Among such literature, the gastrocolic trunk of Henle (GTH) seems to be the most reliable landmark, since the use of GTH was advocated for LRH by Bergamaschi et al.<sup>69</sup> Yamaguchi et al reported a 69% presence rate of GTH in 58 cadavers and that GTH was formed with the right colic vein in 27.5% of cases and with the middle colic vein in 75% of cases.<sup>70</sup> He et al reported the characteristics of GTH based on intraoperative findings during LRH from 371 patients.<sup>71</sup> In their study, GTH was present in 97.8% of patients (363 of 371), and it was most commonly formed with the right colic vein alone. They emphasized the relatively short length of GTH (8.5 mm on average, ranging from 2 to 30 mm), which might carry a risk of bleeding. A recent review by Peltrini et al revealed that GTH was found in 74% of cadaver studies and in 86% of radiological studies.<sup>72</sup> The superior right colic vein (SRCV) joins the right gastroepiploic vein and the anterior superior pancreaticoduodenal vein, forming GTH in most cases.

On the other hand, Sun et al proposed the use of the ileocolic vein as an anatomical landmark during LRC due to its presence in 100% of patients while GTH was present in approximately 80%.<sup>73</sup> Ignjatovic et al recommended SRCV as a landmark instead of GTH because GTH is not easily accessible due to its tight relations with the right colon arteries.<sup>74</sup> Komolafe et al use the head of the pancreas as a landmark for mobilization of the transverse colon with proximal isolation and ligation of the middle colic artery.<sup>75</sup> Garcia-Granero et al provided the fusion fascia of Fredet as an essential embryological landmark during LRH, which corresponds to the plane between the ascending mesocolon and the visceral duodenal-pancreatic peritoneum.<sup>76</sup>

Although all landmarks seem useful and reliable, the anatomical knowledge of vascular and organ structures would be the most important for a secured surgical procedure despite the considerable anatomical variability, as advocated by Peltrini et al.<sup>72</sup>

## 8 | CONCLUSION

Although LRH is one of the most common surgeries for colorectal cancer, it comes with various issues currently debated among colorectal surgeons. These issues seem to be mainly caused by complex anatomy encountered during LRH, including a wide variation in vascular anatomy. Substantial excellent surgical techniques have been developed to overcome these problems, and more novel approaches or devices will be invented in the future. However, deep understanding of both anatomical variation and characteristics of each approach would be essential to minimize adverse effects and maximize patient benefits after LRH.

## DISCLOSURE

Conflict of Interest: The authors have no conflicts of interest.

## ORCID

Takeru Matsuda  <https://orcid.org/0000-0002-9541-856X>

Hiroshi Hasegawa  <https://orcid.org/0000-0003-1545-0509>

Yoshihiro Kakeji  <https://orcid.org/0000-0002-2727-0241>

## REFERENCES

- Jacobs M, Verdeja JC, Goldstein HS. Minimally invasive colon resection (laparoscopic colectomy). *Surg Laparosc Endosc*. 1991;1(3):144–50.
- Buunen M, Veldkamp R, Hop WC, Kuhry E, Jeekel J, Haglind E, et al. Survival after laparoscopic surgery versus open surgery for colon cancer: long-term outcome of a randomised clinical trial. *Lancet Oncol*. 2009;10(1):44–52.
- Guillou PJ, Quirke P, Thorpe H, Walker J, Jayne DG, Smith AM, et al. Short-term endpoints of conventional versus laparoscopic-assisted surgery in patients with colorectal cancer (MRC CLASICC trial): multi-centre, randomised controlled trial. *Lancet*. 2005;365(9472):1718–26.
- Jayne DG, Guillou PJ, Thorpe H, Quirke P, Copeland J, Smith AM, et al. Randomised trial of laparoscopic-assisted resection of colorectal carcinoma: 3-year results of the UK MRC CLASICC Trial Group. *J Clin Oncol*. 2007;25(21):3061–8.
- Leung KL, Kwok SP, Lam SC, Lee JF, Yiu RY, Ng SS, et al. Laparoscopic resection of rectosigmoid carcinoma: prospective randomised trial. *Lancet*. 2004;363(9416):1187–92.
- Jurowich C, Lichthardt S, Kastner C, Haubitz I, Prock A, Filser J, et al. Laparoscopic versus open right hemicolectomy in colon carcinoma: A propensity score analysis of the DGAV StuDoQ ColonCancer registry. *PLoS One*. 2019;14(6):e0218829.
- Kakeji Y, Takahashi A, Udagawa H, Unno M, Endo I, Kunisaki C, et al. Surgical outcomes in gastroenterological surgery in Japan: Report of National Clinical database 2011–2016. *Ann Gastroenterol Surg*. 2018;2(1):37–54.
- Hasegawa H, Takahashi A, Kakeji Y, Unno M, Endo I, Kunisaki C, et al. Surgical outcomes of gastroenterological surgery in Japan: report of the National Clinical Database 2011–2017. *Ann Gastroenterol Surg*. 2019;3(4):426–50.
- Kitano S, Inomata M, Mizusawa J, Katayama H, Watanabe M, Yamamoto S, et al. Survival outcomes following laparoscopic versus open D3 dissection for stage II or III colon cancer (JCOG0404): a phase 3, randomised controlled trial. *Lancet Gastroenterol Hepatol*. 2017;2(4):261–8.
- Yamamoto S, Inomata M, Katayama H, Mizusawa J, Etoh T, Konishi F, et al. Short-term surgical outcomes from a randomized controlled trial to evaluate laparoscopic and open D3 dissection for stage II/III colon cancer: Japan Clinical Oncology Group Study JCOG 0404. *Ann Surg*. 2014;260(1):23–30.
- Arezzo A, Passera R, Ferri V, Gonella F, Cirocchi R, Morino M. Laparoscopic right colectomy reduces short-term mortality and morbidity. Results of a systematic review and meta-analysis. *Int J Colorectal Dis*. 2015;30(11):1457–72.
- Athanasios CD, Markides GA, Kotb A, Jia X, Gonsalves S, Miskovic D. Open compared with laparoscopic complete mesocolic excision with central lymphadenectomy for colon cancer: a systematic review and meta-analysis. *Colorectal Dis*. 2016;18(7):O224–O235.
- Feo CF, Feo CV, Fancellu A, Ginesu GC, Cherchi G, Zese M, et al. Laparoscopic versus open transverse-incision right hemicolectomy: a retrospective comparison study. *ANZ J Surg*. 2019;89(7–8):e292–e296.
- Rausa E, Kelly ME, Asti E, Aiolfi A, Bonitta G, Bonavina L. Right hemicolectomy: a network meta-analysis comparing open,

- laparoscopic-assisted, total laparoscopic, and robotic approach. *Surg Endosc.* 2019;33(4):1020–32.
15. Widmar M, Keskin M, Strombom P, Beltran P, Chow OS, Smith JJ, et al. Lymph node yield in right colectomy for cancer: a comparison of open, laparoscopic and robotic approaches. *Colorectal Dis.* 2017;19(10):888–94.
  16. Zimmermann M, Benecke C, Jung C, Hoffmann M, Nolde J, Schlöricke E, et al. Laparoscopic resection of right colon cancer—a matched pairs analysis. *Int J Colorectal Dis.* 2016;31(7):1291–7.
  17. Dolejs SC, Waters JA, Ceppa EP, Zarza BL. Laparoscopic versus robotic colectomy: a national surgical quality improvement project analysis. *Surg Endosc.* 2017;31(6):2387–96.
  18. Ma S, Chen Y, Chen Y, Guo T, Yang X, Lu Y, et al. Short-term outcomes of robotic-assisted right colectomy compared with laparoscopic surgery: a systematic review and meta-analysis. *Asian J Surg.* 2019;42(5):589–98.
  19. Park JS, Kang H, Park SY, Kim HJ, Woo IT, Park IK, et al. Long-term oncologic after robotic versus laparoscopic right colectomy: a prospective randomized study. *Surg Endosc.* 2019;33(9):2975–81.
  20. Rondelli F, Balzarotti R, Villa F, Guerra A, Avenia N, Mariani E, et al. Is robot-assisted laparoscopic right colectomy more effective than the conventional laparoscopic procedure? A meta-analysis of short-term outcomes. *Int J Surg.* 2015;18:75–82.
  21. Solaini L, Bazzocchi F, Cavaliere D, Avanzolini A, Cucchetti A, Ercolani G. Robotic versus laparoscopic right colectomy: an updated systematic review and meta-analysis. *Surg Endosc.* 2018;32(3):1104–10.
  22. Spinoglio G, Bianchi PP, Marano A, Priora F, Lenti LM, Ravazzoni F, et al. Robotic versus laparoscopic right colectomy with complete mesocolic excision for the treatment of colon cancer: perioperative outcomes and 5-year survival in a consecutive series of 202 patients. *Ann Surg Oncol.* 2018;25(12):3580–6.
  23. Trastulli S, Coratti A, Guarino S, Piagnerelli R, Annecchiarico M, Coratti F, et al. Robotic right colectomy with intracorporeal anastomosis compared with laparoscopic right colectomy with extracorporeal and intracorporeal anastomosis: a retrospective multicentre study. *Surg Endosc.* 2015;29(6):1512–21.
  24. Rawlings AL, Woodland JH, Vegunta RK, Crawford DL. Robotic versus laparoscopic colectomy. *Surg Endosc.* 2007;21(10):1701–8.
  25. Park JS, Choi GS, Park SY, Kim HJ, Ryuk JP. Randomized clinical trial of robot-assisted versus standard laparoscopic right colectomy. *Br J Surg.* 2012;99(9):1219–26.
  26. Hoffman GC, Baker JW, Fitchett CW, Vansant JH. Laparoscopic-assisted colectomy. Initial experience. *Ann Surg.* 1994;219(6):732–56.
  27. Hasegawa S, Kawamura J, Nagayama S, Nomura A, Kondo K, Sakai Y. Medially approached radical lymph node dissection along the surgical trunk for advanced right-sided colon cancers. *Surg Endosc.* 2007;21(9):1657.
  28. Liang JT, Lai HS, Lee PH. Laparoscopic medial-to-lateral approach for the curative resection of right-sided colon cancer. *Ann Surg Oncol.* 2007;14(6):1878–9.
  29. Pigazzi A, Hellan M, Ewing DR, Paz BI, Ballantyne GH. Laparoscopic medial-to-lateral colon dissection: how and why. *J Gastrointest Surg.* 2007;11(6):778–82.
  30. Rotholtz NA, Bun ME, Tessio M, Lencinas SM, Laporte M, Aued ML, et al. Laparoscopic colectomy: medial versus lateral approach. *Surg Laparosc Endosc Percutan Tech.* 2009;19(1):43–7.
  31. Veldkamp R, Gholghesaei M, Bonjer HJ, Meijer DW, Buunen M, Jeekel J, et al. Laparoscopic resection of colon Cancer: consensus of the European Association of Endoscopic Surgery (EAES). *Surg Endosc.* 2004;18(8):1163–85.
  32. Ding J, Liao GQ, Xia Y, Zhang ZM, Pan Y, Liu S, et al. Medial versus lateral approach in laparoscopic colorectal resection: a systematic review and meta-analysis. *World J Surg.* 2013;37(4):863–72.
  33. Hajibandeh S, Hajibandeh S, Navid A, Sarma DR, Eltair M, Mankotia R, et al. Meta-analysis of medial-to-lateral versus lateral-to-medial colorectal mobilisation during laparoscopic colorectal surgery. *Int J Colorectal Dis.* 2019;34(5):787–99.
  34. Matsuda T, Iwasaki T, Mitsutsuji M, Hirata K, Maekawa Y, Tanaka T, et al. Cranial-to-caudal approach for radical lymph node dissection along the surgical trunk in laparoscopic right hemicolectomy. *Surg Endosc.* 2015;29(4):1001.
  35. Matsuda T, Iwasaki T, Sumi Y, Yamashita K, Hasegawa H, Yamamoto M, et al. Laparoscopic complete mesocolic excision for right-sided colon cancer using a cranial approach: anatomical and embryological consideration. *Int J Colorectal Dis.* 2017;32(1):139–41.
  36. Li F, Zhou X, Wang B, Guo L, Wang J, Wang W, et al. Comparison between different approaches applied in laparoscopic right hemicolectomy: A systematic review and network meta-analysis. *Int J Surg.* 2017;48:74–82.
  37. Benz S, Tam Y, Tannapfel A, Stricker I. The uncinate process first approach: a novel technique for laparoscopic right hemicolectomy with complete mesocolic excision. *Surg Endosc.* 2016;30(5):1930–7.
  38. Egi H, Nakashima I, Hattori M, Mukai S, Kochi M, Taguchi K, et al. Surgical techniques for advanced transverse colon cancer using the pincer approach of the transverse mesocolon. *Surg Endosc.* 2019;33(2):639–43.
  39. Mori S, Kita Y, Baba K, Yanagi M, Tanabe K, Uchikado Y, et al. Laparoscopic complete mesocolic excision via combined medial and cranial approaches for transverse colon cancer. *Surg Today.* 2017;47(5):643–9.
  40. Yi XJ, Lu XQ, Li HM, Wang W, Xiong WJ, Wan J, et al. Feasibility and efficacy of laparoscopic radical right hemicolectomy with complete mesocolic excision using an 'artery-first' approach. *Gastroenterol Rep (Oxf).* 2019;7(3):199–204.
  41. Schulte Am Esch J, Iosivan SI, Steinfurth F, Mahdi A, Förster C, Wilkens L, et al. A standardized suprapubic bottom-to-up approach in robotic right colectomy: technical and oncological advances for complete mesocolic excision (CME). *BMC Surg.* 2019;19(1):72.
  42. Anania G, Agresta F, Artioli E, Rubino S, Resta G, Vettoretto N, et al. Laparoscopic right hemicolectomy: the SICE (Società Italiana di Chirurgia Endoscopica e Nuove Tecnologie) network prospective trial on 1225 cases comparing intra corporeal versus extra corporeal ileo-colic side-to-side anastomosis. *Surgical Endoscopy.* 2019.<http://dx.doi.org/10.1007/s00464-019-07255-2>.
  43. Grams J, Tong W, Greenstein AJ, Salky B. Comparison of intracorporeal versus extracorporeal anastomosis in laparoscopic-assisted hemicolectomy. *Surg Endosc.* 2010;24(8):1886–91.
  44. Scatizzi M, Kröning KC, Borrelli A, Andan G, Lenzi E, Feroci F. Extracorporeal versus intracorporeal anastomosis after laparoscopic right colectomy for cancer: a case-control study. *World J Surg.* 2010;34(12):2902–8.
  45. Hellan M, Anderson C, Pigazzi A. Extracorporeal versus intracorporeal anastomosis for laparoscopic right hemicolectomy. *JSLs.* 2009;13(3):312–7.
  46. Lee KH, Ho J, Akmal Y, Nelson R, Pigazzi A. Short- and long-term outcomes of intracorporeal versus extracorporeal ileocolic anastomosis in laparoscopic right hemicolectomy for colon cancer. *Surg Endosc.* 2013;27(6):1986–90.
  47. Magistro C, Lernia SD, Ferrari G, Zullino A, Mazzola M, De Martini P, et al. Totally laparoscopic versus laparoscopic-assisted right colectomy for colon cancer: is there any advantage in short-term outcomes? A prospective comparative assessment in our center. *Surg Endosc.* 2013;27(7):2613–8.
  48. Allaix ME, Degiuli M, Bonino MA, Arezzo A, Mistrangelo M, Passera R, et al. Intracorporeal or extracorporeal ileocolic anastomosis after laparoscopic right colectomy: a double-blinded randomized controlled trial. *Ann Surg.* 2019;270(5):762–7.

49. Bollo J, Turrado V, Rabal A, Carrillo E, Gich I, Martinez MC, et al. Randomized clinical trial of intracorporeal versus extracorporeal anastomosis in laparoscopic right colectomy (IEA trial). *Br J Surg*. 2020;107(4):364–72.
50. Widmar M, Aggarwal P, Keskin M, et al. Intracorporeal anastomoses in minimally invasive right colectomies are associated with fewer incisional hernias and shorter length of stay. *Dis Colon Rectum*. 2020;63(5):685–92.
51. Bertelsen CA, Neuenschwander AU, Jansen JE, Wilhelmsen M, Kirkegaard-Klitbo A, Tenma JR, et al. Disease-free survival after complete mesocolic excision compared with conventional colon cancer surgery: a retrospective, population-based study. *Lancet Oncol*. 2015;16(2):161–8.
52. Sondenaa K, Quirke P, Hohenberger W, Sugihara K, Kobayashi H, Kessler H, et al. The rationale behind complete mesocolic excision (CME) and a central vascular ligation for colon cancer in open and laparoscopic surgery: proceedings of a consensus conference. *Int J Colorectal Dis*. 2014;29(4):419–28.
53. Hohenberger W, Weber K, Matzel K, Papadopoulos T, Merkel S. Standardized surgery for colonic cancer: complete mesocolic excision and central ligation - technical notes and outcome. *Colorectal Dis*. 2009;11(4):354–64.
54. West NP, Hohenberger W, Weber K, Perrakis A, Finan PJ, Quirke P. Complete mesocolic excision with central vascular ligation produces an oncologically superior specimen compared with standard surgery for carcinoma of the colon. *J Clin Oncol*. 2010;28(2):272–8.
55. Shin JK, Kim HC, Lee WY, Yun SH, Cho YB, Huh JW, et al. Laparoscopic modified mesocolic excision with central vascular ligation in right-sided colon cancer shows better short- and long-term outcomes compared with the open approach in propensity score analysis. *Surg Endosc*. 2018;32(6):2721–31.
56. Bertelsen CA, Neuenschwander AU, Jansen JE, Tenma JR, Wilhelmsen M, Kirkegaard-Klitbo A, et al. 5-year outcome after complete mesocolic excision for right-sided colon cancer: a population-based cohort study. *Lancet Oncol*. 2019;20(11):1556–65.
57. Hashiguchi Y, Muro K, Saito Y, Ito Y, Ajioka Y, Hamaguchi T, et al. Japanese Society for Cancer of the Colon and Rectum (JSCCR) guidelines 2019 for the treatment of colorectal cancer. *Int J Clin Oncol*. 2020;25(1):1–42.
58. Japanese Society for Cancer of the Colon and Rectum. Japanese classification of colorectal, appendiceal, and anal carcinoma: the 3d English Edition [Secondary Publication]. *J Anus Rectum Colon*. 2019;3(4):175–95.
59. Kanemitsu Y, Komori K, Kimura K, Kato T. D3 lymph node dissection in right hemicolectomy with a no-touch isolation technique in patients with colon cancer. *Dis Colon Rectum*. 2013;56(7):815–24.
60. Han DP, Lu AG, Feng H, Wang PX, Cao QF, Zong YP, et al. Long-term results of laparoscopy-assisted radical right hemicolectomy with D3 lymphadenectomy: clinical analysis with 177 cases. *Int J Colorectal Dis*. 2013;28(5):623–9.
61. Mukai M, Ito I, Mukoyama S, Tajima T, Saito Y, Nakasaki H, et al. Improvement of 10-year survival by Japanese radical lymph node dissection in patients with Dukes' B and C colorectal cancer: a 17-year retrospective study. *Oncol Rep*. 2003;10(4):927–34.
62. Nakajima K, Inomata M, Akagi T, Etoh T, Sugihara K, Watanabe M, et al. Quality control by photo documentation for evaluation of laparoscopic and open colectomy with D3 resection for stage II/III colorectal cancer: Japan Clinical Oncology Group Study JCOG 0404. *Jpn J Clin Oncol*. 2014;44(9):799–806.
63. Kataoka K, Beppu N, Shiozawa M, Ikeda M, Tomita N, Kobayashi H, et al. Colorectal cancer treated by resection and extended lymphadenectomy: patterns of spread in left- and right-sided tumours. *Br J Surg*. 2020;107(8):1070–8.
64. West NP, Kobayashi H, Takahashi K, Perrakis A, Weber K, Hohenberger W, et al. Understanding optimal colonic cancer surgery: comparison of Japanese D3 resection and European complete mesocolic excision with central vascular ligation. *J Clin Oncol*. 2012;30(15):1763–9.
65. Kobayashi H, West NP, Takahashi K, Perrakis A, Weber K, Hohenberger W, et al. Quality of surgery for stage III colon cancer: comparison between England, Germany, and Japan. *Ann Surg Oncol*. 2014;21(Suppl 3):S398–404.
66. Bertelsen CA, Neuenschwander AU, Jansen JE, Kirkegaard-Klitbo A, Tenma JR, Wilhelmsen M, et al. Short-term outcomes after complete mesocolic excision compared with 'conventional' colonic cancer surgery. *Br J Surg*. 2016;103(5):581–9.
67. Karachun A, Panaiotti L, Chernikovskiy I, Achkasov S, Gevorgyan Y, Savanovich N, et al. Short-term outcomes of a multicentre randomized clinical trial comparing D2 versus D3 lymph node dissection for colonic cancer (COLD trial). *Br J Surg*. 2020;107(5):499–508.
68. Sammour T, Malakorn S, Thampany R, Kaur H, Bednarski BK, Messick CA, et al. Selective central vascular ligation (D3 lymphadenectomy) in patients undergoing minimally invasive complete mesocolic excision for colon cancer: optimizing the risk-benefit equation. *Colorectal Dis*. 2020;22(1):53–61.
69. Bergamaschi R, Schochet E, Haughe C, Burke M, Reed JF 3rd, Arnaud JP. Standardized laparoscopic intracorporeal right colectomy for cancer: short-term outcome in 111 unselected patients. *Dis Colon Rectum*. 2008;51(9):1350–5.
70. Yamaguchi S, Kuroyanagi H, Milsom JW, Sim R, Shimada H. Venous anatomy of the right colon: precise structure of the major veins and gastrocolic trunk in 58 cadavers. *Dis Colon Rectum*. 2002;45(10):1337–40.
71. He Z, Su H, Ye K, Sun Y, Guo Y, Wang Q, Li Y, et al. Anatomical characteristics and classifications of gastrocolic trunk of Henle in laparoscopic right colectomy: preliminary results of multicenter observational study. *Surgical Endoscopy*. 2019.<http://dx.doi.org/10.1007/s00464-019-07247-2>.
72. Peltrini R, Luglio G, Pagano G, Sacco M, Sollazzo V, Bucci L. Gastrocolic trunk of Henle and its variants: review of the literature and clinical relevance in colectomy for right-sided colon cancer. *Surg Radiol Anat*. 2019;41(8):879–87.
73. Sun KK, Zhao H. Vascular anatomical variation in laparoscopic right hemicolectomy. *Asian J Surg*. 2020;43(1):9–12.
74. Ignjatovic D, Spasojevic M, Stimec B. Can the gastrocolic trunk of Henle serve as an anatomical landmark in laparoscopic right colectomy? A postmortem anatomical study. *Am J Surg*. 2010;199(2):249–54.
75. Komolafe OO, Melani AG, Véo CA, Denadai MV, de Oliveira JC. Laparoscopic mobilization for resection of the transverse colon for cancer: a simple, reproducible method. *Surg Laparosc Endosc Percutan Tech*. 2012;22(5):e267–e270.
76. Garcia-Granero A, Pellino G, Frasson M, et al. The fusion fascia of Fredet: an important embryological landmark for complete mesocolic excision and D3-lymphadenectomy in right colon cancer. *Surg Endosc*. 2019;33(11):3842–50.

**How to cite this article:** Matsuda T, Yamashita K, Hasegawa H, Utsumi M, Kakeji Y. Current status and trend of laparoscopic right hemicolectomy for colon cancer. *Ann Gastroenterol Surg*. 2020;4:521–527. <https://doi.org/10.1002/ags3.12373>