



# End-of-life home care of an interstitial pneumonia patient supported by high-flow nasal cannula therapy: A case report

Goda, Ken  
Kenzaka, Tsuneaki  
Kuriyama, Kyosuke  
Hoshijima, Masahiko  
Akita, Hozuka

---

## (Citation)

World Journal of Clinical Cases, 8(20):4853-4857

## (Issue Date)

2020-10-26

## (Resource Type)

journal article

## (Version)

Version of Record

## (Rights)

© The Author(s) 2020. Published by Baishideng Publishing Group Inc. All rights reserved.

This article is an open-access article that was selected by an in-house editor and fully peer-reviewed by external reviewers. It is distributed in accordance with the...

## (URL)

<https://hdl.handle.net/20.500.14094/90007680>



## End-of-life home care of an interstitial pneumonia patient supported by high-flow nasal cannula therapy: A case report

Ken Goda, Tsuneaki Kenzaka, Kyosuke Kuriyama, Masahiko Hoshijima, Hozuka Akita

**ORCID number:** Ken Goda 0000-0002-2462-1157; Tsuneaki Kenzaka 0000-0002-3120-6605; Kyosuke Kuriyama 0000-0001-8854-3314; Masahiko Hoshijima 0000-0002-0616-7317; Hozuka Akita 0000-0002-7612-9703.

**Author contributions:** Goda K managed the case and prepared and revised the manuscript; Kenzaka T assisted with manuscript preparation, correction, and revision; Kuriyama K and Hoshijima M managed the case and assisted with manuscript preparation, correction, and revision; Akita H assisted with manuscript preparation, correction, and revision. All authors have read and approved the final version of the manuscript.

**Informed consent statement:** Written informed consent was obtained from the patient's wife for the publication of this case report and accompanying images. A copy of the written consent is available for review by the Editor of this journal.

**Conflict-of-interest statement:** The authors declare that they have no competing interests.

**CARE Checklist (2016) statement:** The authors have read the CARE Checklist (2016), and the manuscript was prepared and

**Ken Goda, Tsuneaki Kenzaka, Masahiko Hoshijima, Hozuka Akita**, Department of Internal Medicine, Hyogo Prefectural Tamba Medical Center, Tamba 669-3495, Japan

**Ken Goda, Tsuneaki Kenzaka**, Division of Community Medicine and Career Development, Kobe University Graduate School of Medicine, Kobe 652-0032, Japan

**Ken Goda, Tsuneaki Kenzaka**, Department of Medicine, Tamba City mirune Clinic, Tamba 669-3464, Japan

**Kyosuke Kuriyama**, Clinical Engineer, Nursing Department, Hyogo Prefectural Tamba Medical Center, Tamba 669-3495, Japan

**Corresponding author:** Tsuneaki Kenzaka, MD, PhD, Professor, Division of Community Medicine and Career Development, Kobe University Graduate School of Medicine, 2-1-5, Arata-cho, Hyogo-ku, Kobe 652-0032, Japan. [smile.kenzaka@jichi.ac.jp](mailto:smile.kenzaka@jichi.ac.jp)

### Abstract

#### BACKGROUND

High-flow nasal cannula (HFNC) therapy and morphine continuous subcutaneous infusion (CSI) have been used to ameliorate dyspnea in non-cancer patients with end-stage respiratory diseases, including chronic obstructive pulmonary disease and interstitial pneumonia, primarily in hospital settings. However, it is rare to perform home-based medical treatment using these. We observe a case to assess the feasibility of this treatment strategy.

#### CASE SUMMARY

Here, we report a case of a 75-year-old man who was diagnosed with interstitial pneumonia 11 years ago and was successfully nursed at home during his terminal phase for over 10 mo without hospitalization, by introducing domiciliary uses of HFNC and morphine CSI with a patient-controlled analgesia device.

#### CONCLUSION

Active utilization of HFNC and morphine CSI with patient-controlled analgesia device would substantiate successful end-of-life palliative home care of idiopathic interstitial pneumonia patients.

**Key Words:** High flow nasal cannula; Continuous subcutaneous infusion; Morphine; Patient controlled analgesia; Home care; Interstitial pneumonia; Case report

revised according to the CARE Checklist (2016).

**Open-Access:** This article is an open-access article that was selected by an in-house editor and fully peer-reviewed by external reviewers. It is distributed in accordance with the Creative Commons Attribution NonCommercial (CC BY-NC 4.0) license, which permits others to distribute, remix, adapt, build upon this work non-commercially, and license their derivative works on different terms, provided the original work is properly cited and the use is non-commercial. See: <http://creativecommons.org/licenses/by-nc/4.0/>

**Manuscript source:** Unsolicited manuscript

**Received:** August 24, 2020

**Peer-review started:** August 24, 2020

**First decision:** September 13, 2020

**Revised:** September 18, 2020

**Accepted:** September 25, 2020

**Article in press:** September 25, 2020

**Published online:** October 26, 2020

**P-Reviewer:** Chan SM

**S-Editor:** Zhang L

**L-Editor:** A

**P-Editor:** Zhang YL



©The Author(s) 2020. Published by Baishideng Publishing Group Inc. All rights reserved.

**Core Tip:** We propose that active utilization of high-flow nasal cannula and morphine continuous subcutaneous infusion with a patient-controlled analgesia device would substantiate successful palliative care of patients with idiopathic interstitial pneumonia at home, nearing their end-of-life.

**Citation:** Goda K, Kenzaka T, Kuriyama K, Hoshijima M, Akita H. End-of-life home care of an interstitial pneumonia patient supported by high-flow nasal cannula therapy: A case report. *World J Clin Cases* 2020; 8(20): 4853-4857

**URL:** <https://www.wjgnet.com/2307-8960/full/v8/i20/4853.htm>

**DOI:** <https://dx.doi.org/10.12998/wjcc.v8.i20.4853>

## INTRODUCTION

High-flow nasal cannula (HFNC) therapy has been widely used in hospital settings to treat various forms of respiratory disorders. These include acute hypoxemic respiratory failure of patients with congestive heart failure, exacerbation of chronic obstructive pulmonary disease (COPD), lung cancer, and interstitial pneumonia, postoperative respiratory support, post-extubation respiratory support<sup>[1]</sup>. Recently, the use of HFNC has been extended to the palliative care of critically ill patients<sup>[1]</sup>; however, there have been a limited number of reports of the domiciliary uses of HFNC for patients with COPD<sup>[2]</sup> and chronic respiratory tract infection after gastrectomy<sup>[3]</sup>.

Morphine is commonly known to provide effective relief to dyspnea caused by malignant tumors<sup>[4]</sup>. Similarly, it has been shown to be an effective home-based treatment for dyspnea in patients with COPD, at the end of life<sup>[5]</sup>. In contrast, while both oral administration<sup>[6]</sup> and continuous subcutaneous injection (CSI)<sup>[7]</sup> have been used effectively in hospital settings to ease dyspnea in interstitial pneumonia, the domiciliary use of morphine in patients with terminal-stage interstitial pneumonia has not been reported.

Here, we report a case where a patient with severe interstitial pneumonia and frequent relapse of fatal type 1 respiratory failure spent his final 10 mo at home without hospitalization by utilizing HFNC and morphine CSI with a patient-controlled analgesia (PCA) device.

## CASE PRESENTATION

### Chief complaints

A 75-year-old man presented to our hospital with dyspnea.

### History of present illness

He was diagnosed with interstitial pneumonia 11 years ago. He had been treated with prednisolone (5 mg/d) and home oxygen therapy (3 L/min) for 1 year. However, between November of the same year to January of the following year, his lung function deteriorated, leading to hospitalization for 10 times over the next 13 mo for acute type 1 respiratory failure. The maximum length of stay at home between hospitalization was 30 d. Before his final admission to our hospital (his eleventh admission), the patient was at home for 6 d. At that time, hospitalization until the very end of life was proposed to the patient.

### History of past illness

The patient had type 2 diabetes.

### Personal and family history

At home he lived with his wife, and while he could consume food independently, he required assistance in changing clothes. Furthermore, excretion was done on the floor, and bathing was not possible due to restricted movements caused by exertion

dyspnea. His modified Medical Research Council grade was 4. He smoked 80 cigarettes a day between the ages of 20 and 50.

### **Physical examination**

The patient's was thin during the final admission. He was fully conscious, with a body temperature of 38.4 °C and a respiratory rate of 57 breaths/min. His SpO<sub>2</sub> was 60% at 15 L oxygen/min with a mask with reservoir and 94% with non-invasive positive pressure ventilation [inspiratory positive airway pressure, 8 cmH<sub>2</sub>O; expiratory positive airway pressure, 4 cmH<sub>2</sub>O, and fraction of inspired oxygen (FiO<sub>2</sub>) 100%]. Fine crackles were heard bilaterally on the chest.

### **Laboratory examinations**

Blood tests showed increases in his white blood cell count [32100 cells/μL, (neutrophils: 48.2%)] and C-reactive protein level (9.12 mg/L); no abnormalities were detected in the patient's urinalysis.

### **Imaging examinations**

Chest X-rays showed reticular shadows on both sides of the lungs, and the computed tomography scan displayed a mixture of frosted glass shadows, reticular shadows, and tractive bronchodilation on both lungs (Figure 1).

---

## **FINAL DIAGNOSIS**

We considered acute exacerbations of interstitial pneumonia and bacterial pneumonia.

---

## **TREATMENT**

Although his general condition improved with piperazine/tazobactam treatment and the use of non-invasive positive pressure ventilation, the effect of orally administered codeine phosphate and morphine hydrochloride to suppress dyspnea and bouts of coughing was limited. Accordingly, morphine CSI (7.2 mg/d) was introduced. HFNC (FiO<sub>2</sub> 35%, 35 L/min) was also used to successfully assist his respiration.

---

## **OUTCOME AND FOLLOW-UP**

Adhering to the patient's wish to stay home, we coordinated with home care support to establish a system at home to provide CSI service with PCA, as well as domiciliary HFNC with oxygen supplied through two oxygen concentrators (maximum productivity 7 L oxygen/min each); then, he was discharged. CSI used a CADD Legacy® (Smiths Medical, St. Paul, MN, United States) with a 50–100-mL disposable medication cassette reservoir, which was replaced weekly. Initially, HFNC was set to provide humidified air of FiO<sub>2</sub> 37% at the rate of 35 L/min. The patient developed pneumonia several times, which was treated with antimicrobials without hospitalization. He survived for 10 more mo within home care.

---

## **DISCUSSION**

We present the case of a patient with advanced stage of interstitial pneumonia, who was treated at home for a long period of time through a combination of HFNC and CSI. To the best of our knowledge, there is no preceding report on the domiciliary use of HFNC for terminal care of patients with interstitial pneumonia, nor reports that successfully used CSI at home in such patients.

Compared to conventional oxygen therapy, HFNC provides more stable high-flow high-concentration oxygen<sup>[8]</sup>. It has a beneficial effect in flushing anatomical dead spaces in the airway<sup>[9]</sup> and improving airway health through heating and humidification<sup>[10,11]</sup>. This has broad implications for inpatients for both acute and terminal stages of lung diseases. The exacerbating symptoms of COPD patients, who are hospitalized, are alleviated by the use of HFNC<sup>[12]</sup>. The long-term high-flow oxygen administration facilitates home-based care for critically ill patients at their end of

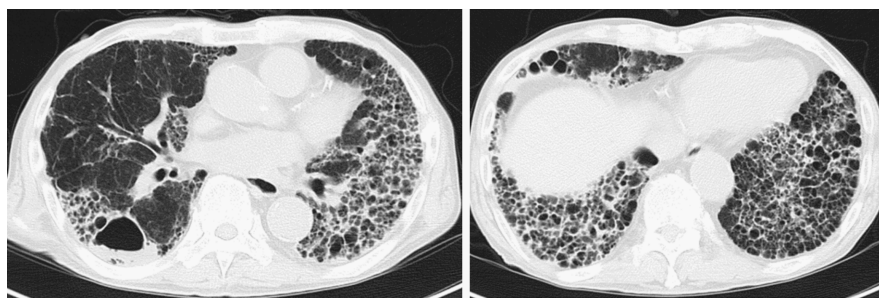

Figure 1 Chest computed tomography at latest admission.

lives<sup>[2,13]</sup>. HFNC also improves respiration in idiopathic interstitial pneumonia<sup>[1]</sup>. Moreover, patients using HFNC can comfortably eat and converse while high-concentration oxygen is administered, maintaining better quality of life. Nonetheless, there have been a limited number of reports of using HFNC to treat critically ill lung disease patients at home at the end of life, mainly due to issues associated with oxygen supplies and securing purified water for humidification. For example, in the current case, the patient needed approximately 10 L of purified distilled water per week, which was supplied through home visiting service by a community pharmacist. The maximum supply of oxygen from the two oxygen concentrators connected together was 14 L/min. We also discussed rescue plans with the local fire department for issues such as unscheduled power outage. Solving these problems was crucial for the success of home care.

Morphine has been reported to be useful for respiratory distress in malignant tumors<sup>[4]</sup>. In COPD, morphine is clearly effective in alleviating dyspnea symptoms in severely ill patients<sup>[14,15]</sup>. It has central and peripheral antitussive effects (*i.e.* alleviation of anxiety and perceptual changes in dyspnea in the center), while decreasing systemic oxygen consumption in the periphery<sup>[16]</sup>. The efficacy of CSI has been demonstrated for interstitial pneumonia<sup>[7]</sup>, which we also confirmed in the current case. CSI of morphine has the advantages over oral or intravascular administration as follows: it does not require a blood vessel, patients' movements are not restricted by infusion lines, and morphine can be administered at a stable rate<sup>[17]</sup>.

The majority of idiopathic interstitial pneumonia cases are progressive and do not respond to therapy. For patients who do not respond to disease specific therapy and who are not candidates for lung transplantation, the focus needs to shift towards end-of-life care<sup>[18]</sup>. The symptoms of dyspnea, persistent cough, and general fatigue are difficult to manage. The prognosis of idiopathic interstitial pneumonia is variable and unpredictable<sup>[19]</sup>. As effective remedies are limited, early introduction of palliative care is important to alleviate symptoms<sup>[18]</sup>. However, this is not generally the case<sup>[20]</sup>. While many patients with interstitial pneumonia wish to spend their last days at home<sup>[21]</sup>, only a small number are actually able to do so<sup>[22,23]</sup>. Patient-related factors such as their own and their families' willingness, and the care environment they accept, are essential to facilitate spending their last days under home care<sup>[24]</sup>. On the other hand, it is necessary to have a factor that can provide medical services including a home-visit medical system and home-visit nursing system<sup>[24]</sup>. Here, we propose that active utilization of HFNC and morphine CSI with a PCA device would substantiate successful palliative care of patients with idiopathic interstitial pneumonia at home nearing their end of life.

## CONCLUSION

We facilitated and examined a case where HFNC and morphine CSI with PCA device were introduced at home to a patient with interstitial pneumonia who had recurrent type 1 respiratory failure; this enabled long-term treatment and home care. Our observations supported the option of having end-of-life medical care at home even in patients with interstitial pneumonia.



## REFERENCES

- 1 **Ito J**, Nagata K, Sato S, Shiraki A, Nishimura N, Izumi S, Tachikawa R, Morimoto T, Tomii K. The clinical practice of high-flow nasal cannula oxygen therapy in adults: A Japanese cross-sectional multicenter survey. *Respir Investig* 2018; **56**: 249-257 [PMID: [29773297](#) DOI: [10.1016/j.resinv.2018.02.002](#)]
- 2 **Nagata K**, Kikuchi T, Horie T, Shiraki A, Kitajima T, Kadowaki T, Tokioka F, Chohnabayashi N, Watanabe A, Sato S, Tomii K. Domiciliary High-Flow Nasal Cannula Oxygen Therapy for Patients with Stable Hypercapnic Chronic Obstructive Pulmonary Disease. *Ann Am Thorac Soc* 2018; **15**: 432-439 [PMID: [29283682](#) DOI: [10.1513/AnnalsATS.201706-425OC](#)]
- 3 **Hamada S**, Tsukino M. The clinical utility of domiciliary nocturnal high-flow nasal cannula in a post-gastrectomy patient with chronic lower respiratory tract infection. *Pulmonology* 2018; **24**: 312-313 [PMID: [30122335](#) DOI: [10.1016/j.pulmoe.2018.07.002](#)]
- 4 **Bruera E**, MacEachern T, Ripamonti C, Hanson J. Subcutaneous morphine for dyspnea in cancer patients. *Ann Intern Med* 1993; **119**: 906-907 [PMID: [8215003](#) DOI: [10.7326/0003-4819-119-9-199311010-00007](#)]
- 5 **Faes K**, Cohen J, Annemans L. Resource Use during the Last Six Months of Life among COPD Patients: A Population-Level Study. *J Pain Symptom Manage* 2018; **56**: 318-326.e7 [PMID: [29902554](#) DOI: [10.1016/j.jpainsymman.2018.06.002](#)]
- 6 **Allen S**, Raut S, Woollard J, Vassallo M. Low dose diamorphine reduces breathlessness without causing a fall in oxygen saturation in elderly patients with end-stage idiopathic pulmonary fibrosis. *Palliat Med* 2005; **19**: 128-130 [PMID: [15810751](#) DOI: [10.1191/0269216305pm998oa](#)]
- 7 **Matsuda Y**, Maeda I, Tachibana K, Nakao K, Sasaki Y, Sugimoto C, Arai T, Tokoro A, Akira M, Inoue Y. Low-Dose Morphine for Dyspnea in Terminally Ill Patients with Idiopathic Interstitial Pneumonias. *J Palliat Med* 2017; **20**: 879-883 [PMID: [28437202](#) DOI: [10.1089/jpm.2016.0432](#)]
- 8 **Dysart K**, Miller TL, Wolfson MR, Shaffer TH. Research in high flow therapy: mechanisms of action. *Respir Med* 2009; **103**: 1400-1405 [PMID: [19467849](#) DOI: [10.1016/j.rmed.2009.04.007](#)]
- 9 **Kernick J**, Magarey J. What is the evidence for the use of high flow nasal cannula oxygen in adult patients admitted to critical care units? *Aust Crit Care* 2010; **23**: 53-70 [PMID: [20206546](#) DOI: [10.1016/j.aucc.2010.01.001](#)]
- 10 **Hasani A**, Chapman TH, McCool D, Smith RE, Dilworth JP, Agnew JE. Domiciliary humidification improves lung mucociliary clearance in patients with bronchiectasis. *Chron Respir Dis* 2008; **5**: 81-86 [PMID: [18539721](#) DOI: [10.1177/1479972307087190](#)]
- 11 **Tomii K**. Indications and limitations of nasal high-flow therapy. *J Care Rehabil* 2015; **25**: 53-57 [DOI: [10.15032/jsr.25.1\\_53](#)]
- 12 **Storgaard LH**, Hockey HU, Laursen BS, Weinreich UM. Long-term effects of oxygen-enriched high-flow nasal cannula treatment in COPD patients with chronic hypoxemic respiratory failure. *Int J Chron Obstruct Pulmon Dis* 2018; **13**: 1195-1205 [PMID: [29713153](#) DOI: [10.2147/COPD.S159666](#)]
- 13 **Dolidon S**, Dupuis J, Molano Valencia LC, Salaün M, Thiberville L, Muir JF, Cuvelier A, Patout M. Characteristics and outcome of patients set up on high-flow oxygen therapy at home. *Ther Adv Respir Dis* 2019; **13**: 1753466619879794 [PMID: [31610722](#) DOI: [10.1177/1753466619879794](#)]
- 14 **Singh D**, Agusti A, Anzueto A, Barnes PJ, Bourbeau J, Celli BR, Criner GJ, Frith P, Halpin DMG, Han M, López Varela MV, Martínez F, Montes de Oca M, Papi A, Pavord ID, Roche N, Sin DD, Stockley R, Vestbo J, Wedzicha JA, Vogelmeier C. Global Strategy for the Diagnosis, Management, and Prevention of Chronic Obstructive Lung Disease: the GOLD science committee report 2019. *Eur Respir J* 2019; **53** [PMID: [30846476](#) DOI: [10.1183/13993003.00164-2019](#)]
- 15 **Rocker GM**, Sinuff T, Horton R, Hernandez P. Advanced chronic obstructive pulmonary disease: innovative approaches to palliation. *J Palliat Med* 2007; **10**: 783-797 [PMID: [17592991](#) DOI: [10.1089/jpm.2007.9951](#)]
- 16 **Kin SC**. Palliative medicine in malignant respiratory diseases. 4th ed. Hawks G, Cherhy NI, Christakis NA, editors. Oxford textbook of palliative medicine. Oxford: Oxford University Press, 2009: 1129-1130
- 17 **Koshi A**, Masaru H. Both switching from a winged needle to a small plastic intravenous catheter and adding dexamethasone to continuous subcutaneous infusion (CSCI) successfully treated inflammatory skin changes caused by CSCI. *Palliat Care Res* 2012; **7**: 112-120 [DOI: [10.2512/jspm.7.112](#)]
- 18 **Garibaldi BT**, Danoff SK. Symptom-based management of the idiopathic interstitial pneumonia. *Respirology* 2016; **21**: 1357-1365 [PMID: [26450007](#) DOI: [10.1111/resp.12649](#)]
- 19 **Wijsenbeek MS**, Holland AE, Swigris JJ, Renzoni EA. Comprehensive Supportive Care for Patients with Fibrosing Interstitial Lung Disease. *Am J Respir Crit Care Med* 2019; **200**: 152-159 [PMID: [31051080](#) DOI: [10.1164/rccm.201903-0614PP](#)]
- 20 **Ahmadi Z**, Wysham NG, Lundström S, Janson C, Currow DC, Ekström M. End-of-life care in oxygen-dependent ILD compared with lung cancer: a national population-based study. *Thorax* 2016; **71**: 510-516 [PMID: [26865603](#) DOI: [10.1136/thoraxjnl-2015-207439](#)]
- 21 **Skorstengaard MH**, Neergaard MA, Andreassen P, Brogaard T, Bendstrup E, Løkke A, Aagaard S, Wiggers H, Bech P, Jensen AB. Preferred Place of Care and Death in Terminally Ill Patients with Lung and Heart Disease Compared to Cancer Patients. *J Palliat Med* 2017; **20**: 1217-1224 [PMID: [28574737](#) DOI: [10.1089/jpm.2017.0082](#)]
- 22 **Rajala K**, Lehto JT, Saarinen M, Sutinen E, Saarto T, Myllärniemi M. End-of-life care of patients with idiopathic pulmonary fibrosis. *BMC Palliat Care* 2016; **15**: 85 [PMID: [27729035](#) DOI: [10.1186/s12904-016-0158-8](#)]
- 23 **Lindell KO**, Liang Z, Hoffman LA, Rosenzweig MQ, Saul MI, Pilewski JM, Gibson KF, Kaminski N. Palliative care and location of death in decedents with idiopathic pulmonary fibrosis. *Chest* 2015; **147**: 423-429 [PMID: [25187973](#) DOI: [10.1378/chest.14-1127](#)]
- 24 **Hattori A**, Uemura K, Masuda Y, Mogi N, Naito M, Iguchi A. [Factors contributing to dying at home in elderly patients who received home care service]. *Nihon Ronen Igakkai Zasshi* 2001; **38**: 399-404 [PMID: [11431898](#) DOI: [10.3143/geriatrics.38.399](#)]



Published by **Baishideng Publishing Group Inc**  
7041 Koll Center Parkway, Suite 160, Pleasanton, CA 94566, USA

**Telephone:** +1-925-3991568

**E-mail:** [bpgoffice@wjgnet.com](mailto:bpgoffice@wjgnet.com)

**Help Desk:** <https://www.f6publishing.com/helpdesk>

<https://www.wjgnet.com>

